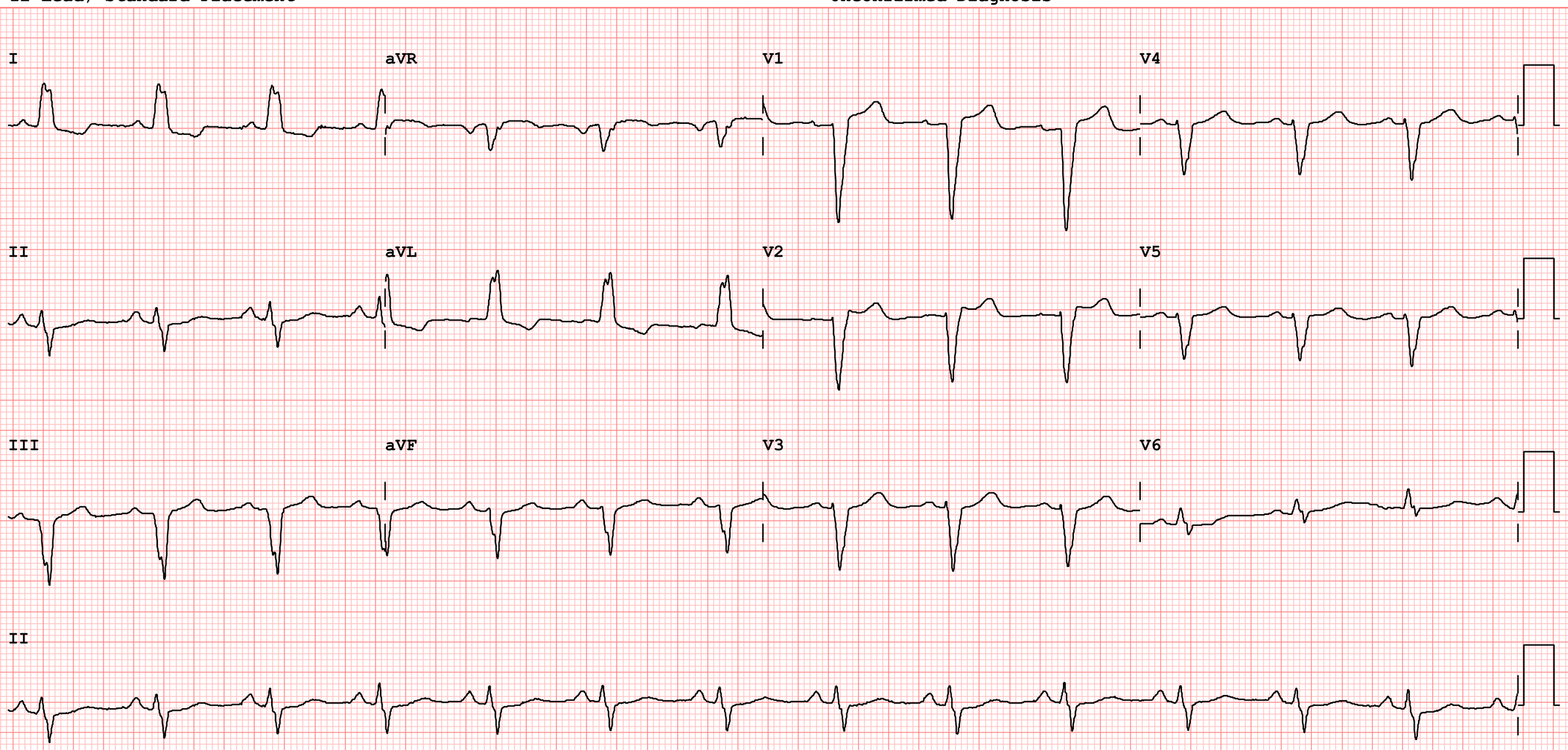
PINNINTI SAROJANA 22/09/2020 15:25:56

58 Years Female SRINIVASA HEART CENTRE,HNK,WGL.

Rate	80	. SINUS RHYTHM	normal P axis, V-rate 50- 99
RR	750	. LEFT BUNDLE BRANCH BLOCK	QRSd>120, broad/notched R
PR	157		
QRSD	126		
QT	398		
QTcB	460		
QTcF	438		
--AXIS--			
P	60		
QRS	-39		
T	129		

- ABNORMAL ECG -

12 Lead; Standard Placement Unconfirmed Diagnosis



Device: Speed: 25 mm/sec Limb: 10 mm/mV Chest: 10.0 mm/mV F 60~ 0.15-150 Hz 100B CL P?